CHILAKALA RAMA 05/05/2021 11:19:27

30 Years Female SRINIVASA HEART CENTRE,HNK,WGL.

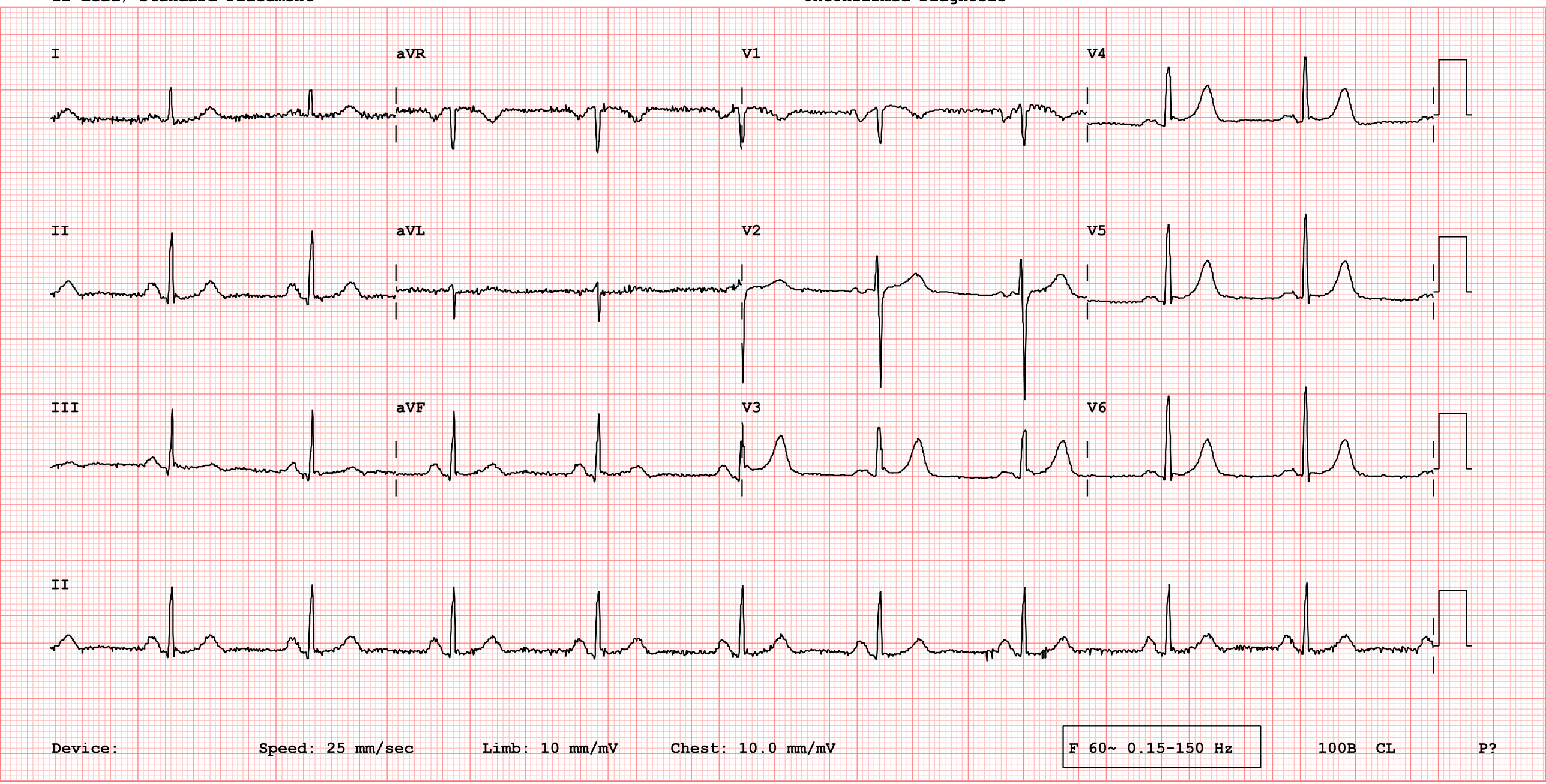
Rate	58
RR	1034
PR	165
QRSD	81
QT	428
QTcB	421
QTcF	423
--AXIS--	
P	70
QRS	68
T	38

. SINUS RHYTHM.....normal P axis, V-rate 50- 99

. RIGHT ATRIAL ENLARGEMENT.....P>0.25mV 2 lds or<-0.24mV aVR/aVL

- ABNORMAL ECG -

12 Lead; Standard Placement Unconfirmed Diagnosis



Device: Speed: 25 mm/sec Limb: 10 mm/mV Chest: 10.0 mm/mV F 60~ 0.15-150 Hz 100B CL P?